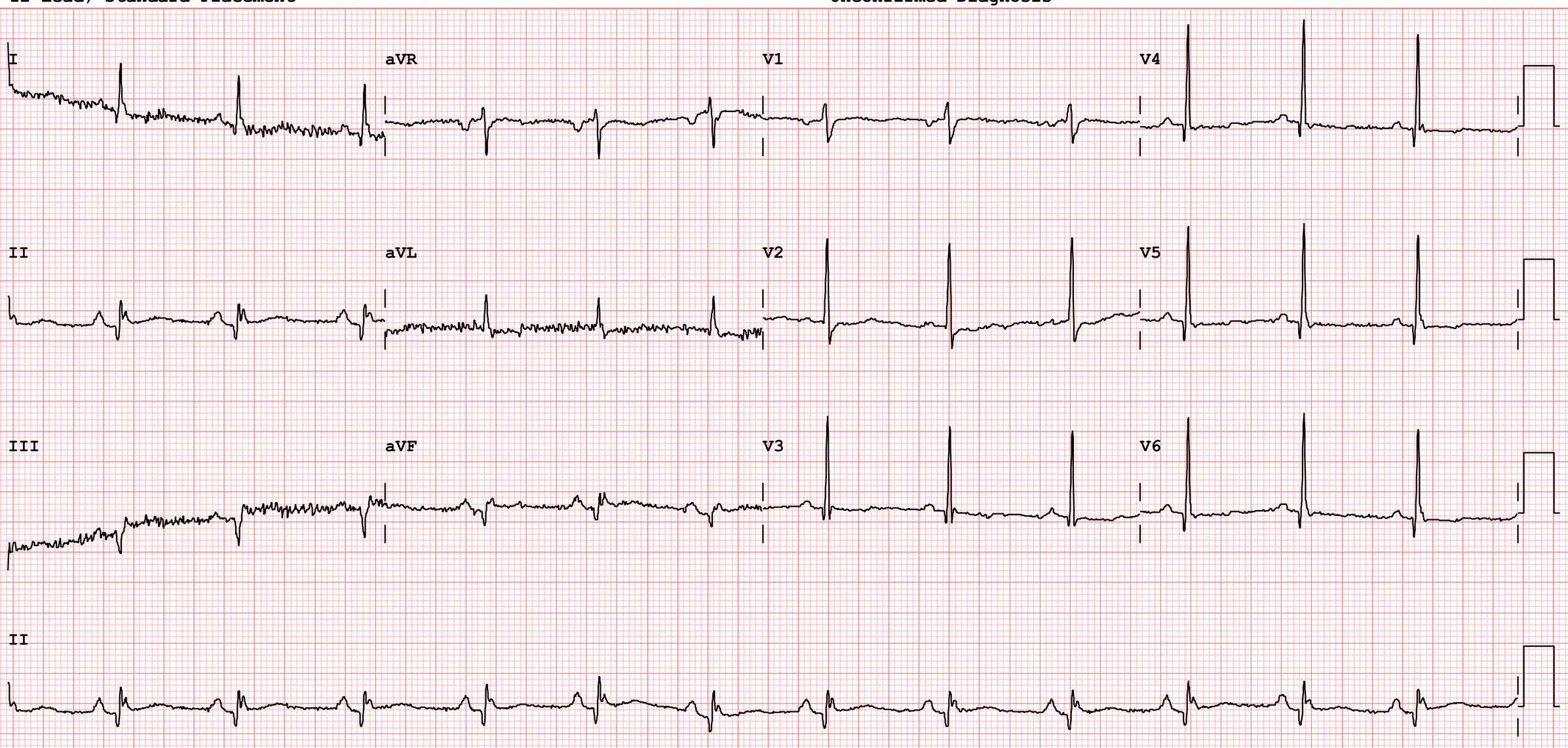
SYED KHAJAKHALEELHUSSAIAN 02/12/2020 12:05:30

75 Years Male SRINIVASA HEART CENTRE,HNK,WGL.

Rate	77	. SINUS RHYTHM	normal P axis, V-rate 50- 99
RR	779	. ABNORMAL R-WAVE PROGRESSION, EARLY TRANSITION	QRS area>0 in V2
PR	161	. INFERIOR INFARCT, OLD	Q >35mS, II III aVF
QRSD	89	. PROLONGED QT INTERVAL	QTc >500mS
QT	462		
QTcB	523		
QTcF	502		
--AXIS--			
P	56		
QRS	15		
T	79		

- ABNORMAL ECG -

12 Lead; Standard Placement Unconfirmed Diagnosis



Device: Speed: 25 mm/sec Limb: 10 mm/mV Chest: 10.0 mm/mV F 60~ 0.15-150 Hz 100B CL P?